ANATOMYNose, Tongue, and Larynx

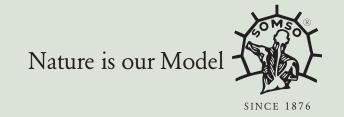

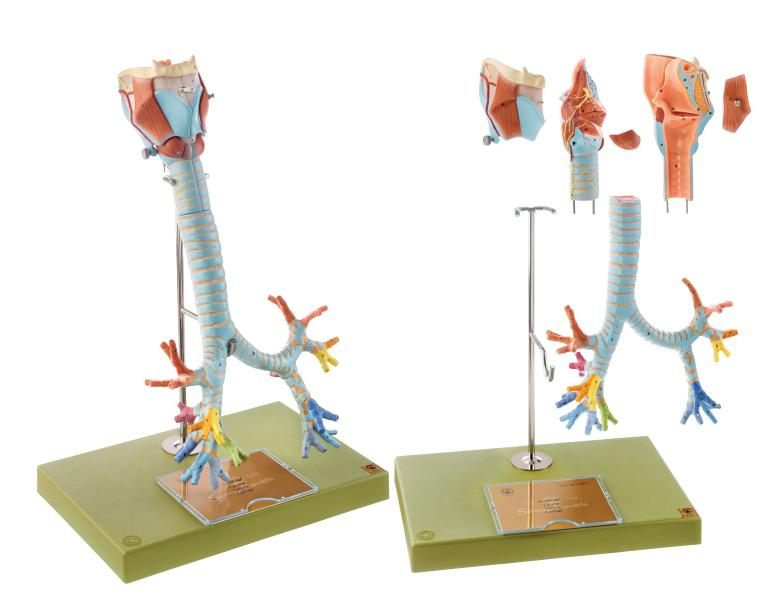

GS 5 • Larynx with Trachea

Enlarged approximately twice, in SOMSO-PLAST®. Larynx and trachea can be separated at the level of the 6th tracheal cartilage. Larynx separates into 2 parts, medially. The right thyroid cartilage, the cricothyroid muscle, and the thyrohyoid muscle are removable. The trachea shows its structure, bifurcation into the main bronchi, and division into the lobular bronchi. Separates into 6 parts. On a stand with green base. Height: 58 cm, width: 39 cm, depth: 26 cm, weight: 2.35 kg